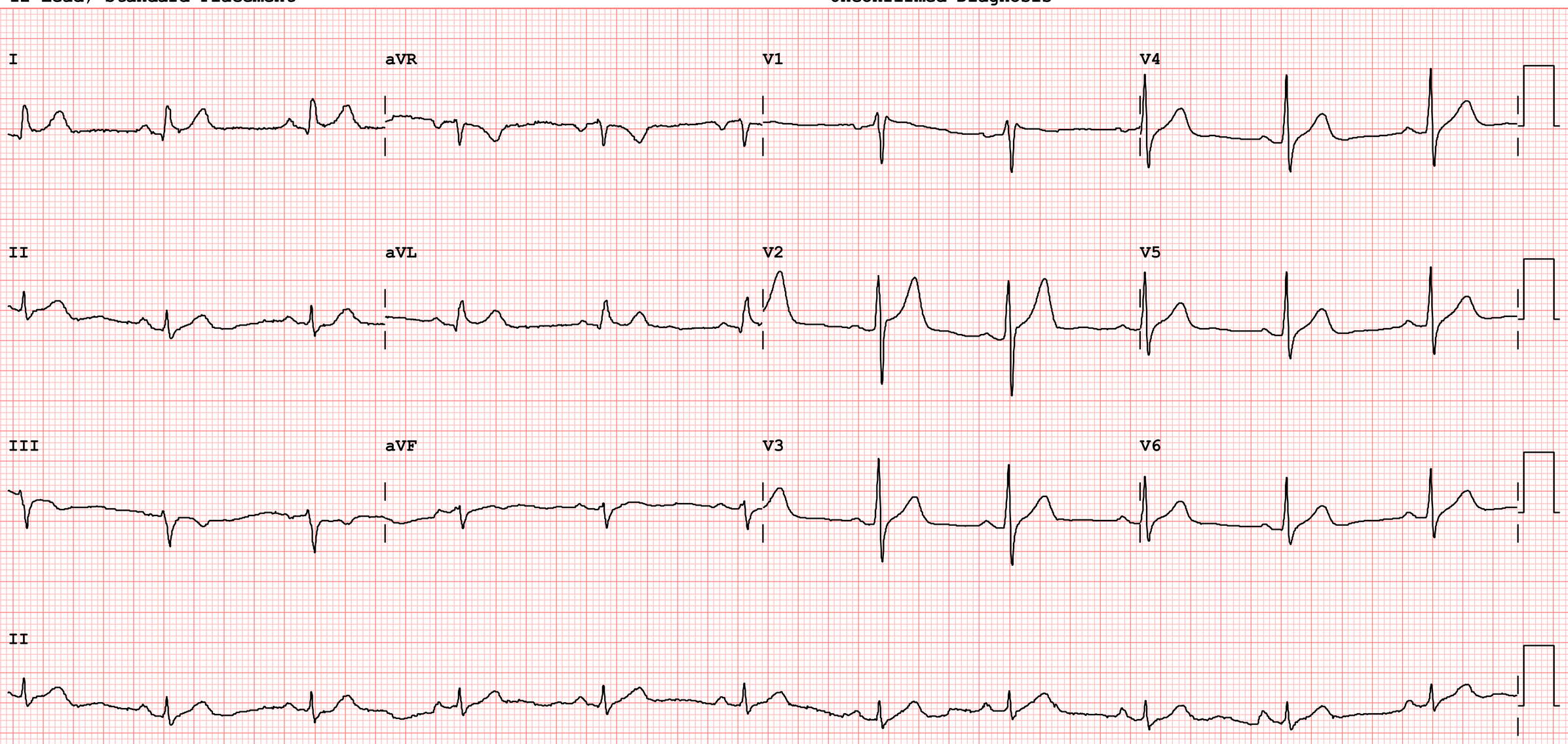
KANUGULA RAJAMOULI 21/04/2022 10:40:06

60 Years Male SRINIVASA HEART CENTRE,HNK,WGL.

Rate	65	. SINUS RHYTHM	normal P axis, V-rate 50- 99
RR	923	. BORDERLINE LEFT AXIS DEVIATION	QRS axis (-15,-29)
PR	162	. BORDERLINE LOW VOLTAGE, EXTREMITY LEADS	all extremity leads <0.6mV
QRSD	90	. RSR' IN V1 OR V2, RIGHT VCD OR RVH	QRS area positive & R' V1/V2
QT	380	. BORDERLINE ST ELEVATION, ANTERIOR LEADS	ST >0.15mV in V1-V4
QTcB	396		
QTcF	390		
--AXIS--			
P	22		
QRS	-21		
T	12		

- BORDERLINE ECG -

12 Lead; Standard Placement Unconfirmed Diagnosis



Device: Speed: 25 mm/sec Limb: 10 mm/mV Chest: 10.0 mm/mV F 60~ 0.15-150 Hz 100B CL P?